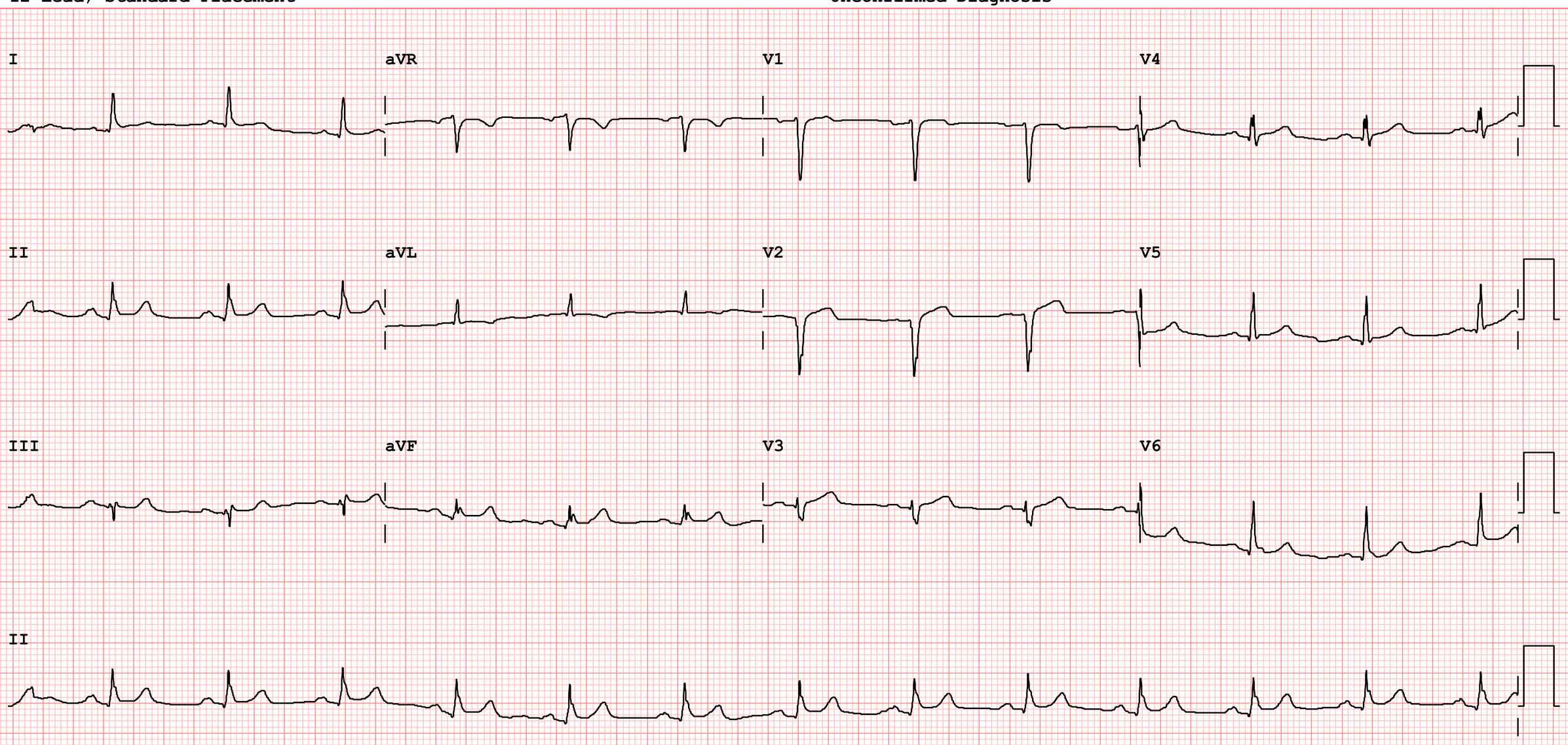
ARV RAJARAO 10/08/2022 11:02:33

75 Years Male SRINIVASA HEART CENTRE,HNK,WGL.

Rate	79	. SINUS RHYTHM.....normal P axis, V-rate 50- 99
RR	759	. LOW VOLTAGE, PRECORDIAL LEADS.....precordial leads <1.0mV
PR	152	. PROBABLE ANTEROSEPTAL INFARCT, OLD.....Q >30mS & abn ST-T, V1-V2
QRSD	87	. MINIMAL ST ELEVATION, INFERIOR LEADS.....ST >0.06mV, II III aVF
QT	339	. BASELINE WANDER IN LEAD(S) V3,V5,V6
QTcB	389	
QTcF	372	
--AXIS--		
P	62	
QRS	38	
T	74	

- ABNORMAL ECG -

12 Lead; Standard Placement Unconfirmed Diagnosis



Device: Speed: 25 mm/sec Limb: 10 mm/mV Chest: 10.0 mm/mV F 60~ 0.15-150 Hz 100B CL P?